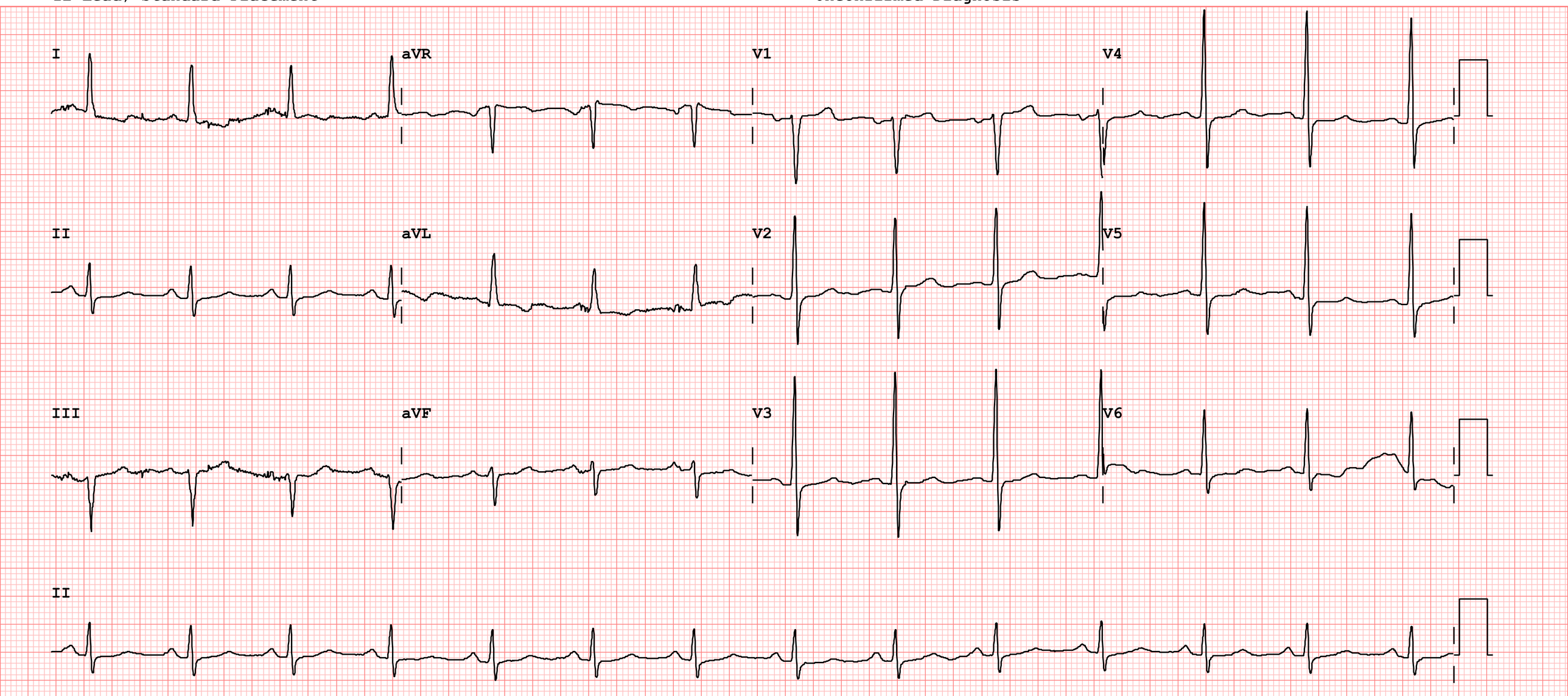
SUNKARI SRIDHAR 10/08/2022 17:52:00

44 Years Male SRINIVASA HEART CENTRE,HNK,WGL.

Rate	83	. SINUS RHYTHM	normal P axis, V-rate 50- 99
RR	723	. BORDERLINE LEFT AXIS DEVIATION	QRS axis (-15,-29)
PR	170	. ABNORMAL R-WAVE PROGRESSION, EARLY TRANSITION	QRS area>0 in V2
QRSD	91	. NONSPECIFIC T ABNORMALITIES, LATERAL LEADS	T <-0.10mV, I aVL V5 V6
QT	376		
QTcB	442		
QTcF	419		
--AXIS--			
P	62		
QRS	-17		
T	72		

- ABNORMAL ECG -

12 Lead; Standard Placement Unconfirmed Diagnosis



Device: Speed: 25 mm/sec Limb: 10 mm/mV Chest: 10.0 mm/mV F 60~ 0.15-150 Hz 100B CL P?